# Annals of Clinical and Medical Case Reports

#### **Case Report**

## Intra-Abdominal Lymphangioma

Ali I1\*, Altaf R1, Anwar S1, Ajma R1, Rizwan B1 and Ali R2

<sup>1</sup>Department of Radiology, Liaquat National Hospital and Medical College, Karachi, Sindh, Pakistan <sup>2</sup>Department of Histopathology, Liaquat National Hospital and Medical College, Karachi, Sindh, Pakistan

#### \*Corresponding author:

Imtiaz Ali,

Department of Radiology, Liaquat National Hospital and Medical College, Karachi, Sindh, Pakistan, Tel: +923337071939; E-mail: imtiazpanhwer17@gmail.com

#### **Keywords:**

Lymphangiomas; Cystic; Abdominal; Children; Benign tumor

### Received: 31 Jan 2022

Accepted: 11 Feb 2022

Published: 17 Feb 2022

J Short Name: ACMCR

**Copyright:** 

©2022 Ali I. This is an open access article distributed under the terms of the Creative Commons Attribution License, which permits unrestricted use, distribution, and build upon your work non-commercially.

#### **Citation:**

Ali I, Intra-Abdominal Lymphangioma. Ann Clin Med Case Rep. 2022; V8(9): 1-5

#### 1. Abstract

Lymphangiomas are rare slowly growing benign tumors derived from lymphatic vessels. They occur in various anatomical locations of body like head, neck and abdomen. Abdominal cystic Lymphangiomas are rare intra-abdominal masses affecting the infants and young children, these may be detected incidentally on radiological investigations or present with abdominal distension, vague abdominal pain and life threatening emergencies like bowel obstruction and torsion of cystic masses. We are discussing the case of an intra- abdominal lymphangioma in a 5 years old girl who presented to the pediatrics outpatient department with complaints of abdominal distention and pain. Her ultrasound and CT scan abdomen with contrast were done. She later underwent surgery and histopathology was sent.

#### 2. Introduction

Abdominal cystic lymphangiomas are very rare congenital benign tumor arising from the lymphatic vessels [1]. These usually occur in pediatric age groups and may be asymptomatic or present with nonspecific symptoms like vague abdominal pain and distention [2, 3]. There are two types of lymphangiomas includes congenital and acquired. The exact cause of these lymphangiomas is unknown but a well-known theory, "blind sac" hypothesis stated that lack of lymphatic connections causes them to proliferate and dilate. They can be developed in any organ of the body, however 95% occur in neck and axillary regions, rest of the 5% occur in the mesentery, retro peritoneum, abdominal viscera, lungs and mediastinum [4]. There are various complications associated with intra- abdominal lymphangiomas including torsion, infection, bleeding and rupture of cystic masses in lymphangiomas. The definite management of lymphangiomas is surgery, although it can be challenging in some http://acmcasereports.com

cases. Recurrence can be seen in some cases, this is depending on the location, size, and complexity of lesions. Spontaneous regression is less common but can be seen in recurrent lymphangiomas [2]. CT scan and ultrasound are commonly used for the diagnosis of lymphangiomas. The exact and appropriate diagnosis is usually made after surgery on histopathological evaluation 4. Here we are discussing a biopsy proven case of intra-lymphangioma in a 5 years old girl and the characteristic radiological features on CT scan and ultrasound.

#### 3. Case Report

A 5 years old girl with no known co-morbid and insignificant birth history came to the pediatric outpatient department with complaints of abdominal pain and distension. Pediatrician performed an abdominal examination and revealed soft mass in abdomen extending from epigastric region up to the pelvis with mild tenderness on palpation. The initial baseline laboratory investigations were noncontributory. Her past medical and surgical history were unremarkable. She was sent to the radiology department for ultrasound abdomen with query of abdominal mass and intestinal obstruction. Ultrasound demonstrated a large multi-loculated cystic masses in abdomen with no definite internal soft tissue component and internal or peripheral vascularity on color doppler imaging. It was extending from epigastric region up to the pelvis. (figure 1) and reported as an intra-abdominal lymphangioma or other less likely differential included cystic ovarian mass with extension into the abdomen. Furthermore, her CT scan abdomen and pelvis with contrast was performed for further characterization of the cystic abdominal mass, its exact origin, extension, enhancement and involvement of abdominal viscera's. CT scan abdomen demonstrate large non enhancing multi-loculated cystic masses extending from

#### ISSN: 2639-8109 | Volume 8

the epigastric region up to the pelvis, bulk of the mass is seen within the pelvis and in mid abdomen. There is no evidence of calcification, fat, or solid component. The masses are abutting and displacing the adjacent small and large bowel loops without evidence of intra-luminal extension. There is no evidence of bowel obstruction or dilation (figure 2-4). This was reported as an intra-Abdominal Lymphangioma. She was taken to the operation theater after baseline investigations and general anesthesia fitness. Exploratory laparotomy was performed. Her operative findings showed a large multi-loculated cystic mass extending from epigastric region up to the pelvis adherent to the mesentery. There was no evidence involvement of small or large bowel loops. It was full of fluid which was aspirated to get access to the peritoneum and

complete excision of tumor was performed. (Not shown here). The sample was sent for the histopathological examination. Her histopathology shows numerous irregular cystic dilated channels lined by flat attenuated lining. Scattered lymphoid aggregates and mild to moderate inflammatory infiltrates are present in the stroma. No atypia is noted. The cells lining the cystic spaces are positive for immune-histochemical stain CD31 and negative for Cytokeratin and Calretinin. The diagnosis is of a benign lymphatic malformation compatible with lymphangioma (figure 5-7).

Patient was followed in outpatient department of paediatric in our hospital, with no any symptoms, and her post-operative ultrasonography showed no evidence of any mass lesion.

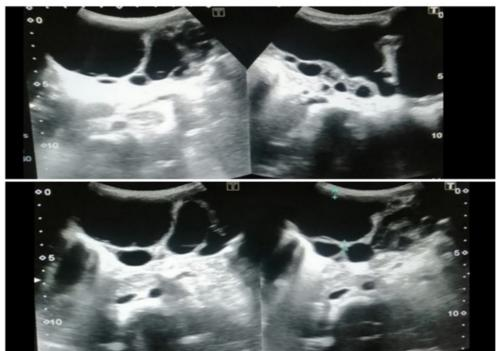

Figure 1: Grey scale ultrasound images of abdomen show multi-loculated cystic mass

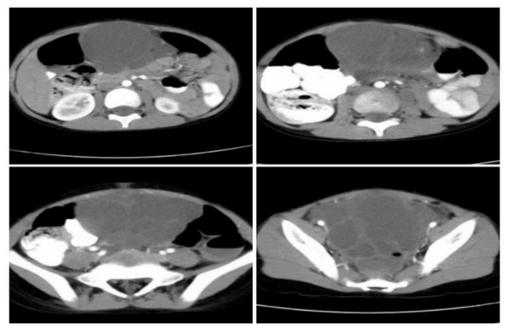

Figure 2: Contrast enhanced axial CT scan abdomen show multi-loculated cystic masses extending from epigastric region up to the pelvis. http://acmcasereports.com

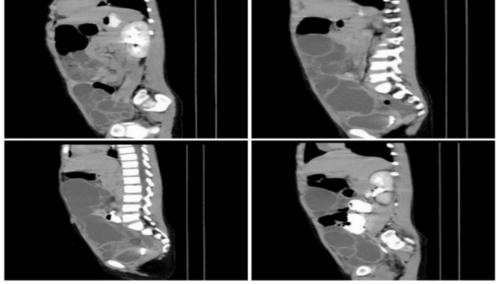

Figure 3: Contrast enhanced sagittal CT scan abdomen images show cystic masses in abdomen and pelvis

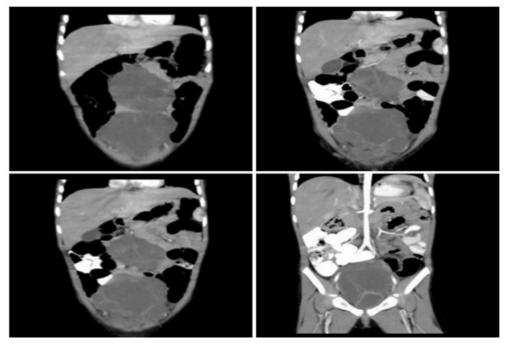

Figure 4: Contrast enhanced coronal CT scan abdomen images show cystic masses in abdomen and pelvis

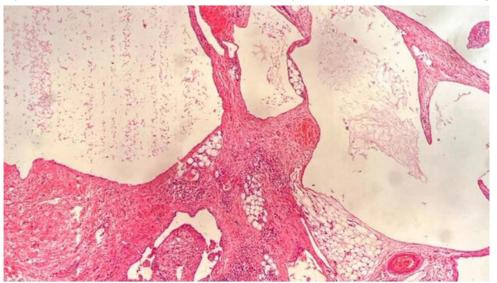

Figure 5: low power view of multiple cystic spaces

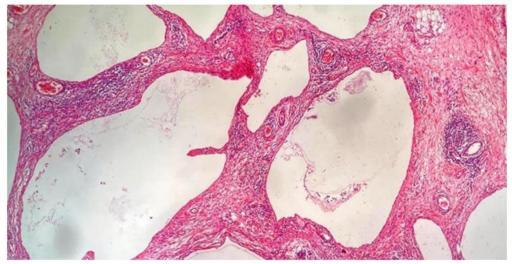

Figure 6: multiple cystic spaces with intervening moderately inflamed stroma with lymphoid aggregates

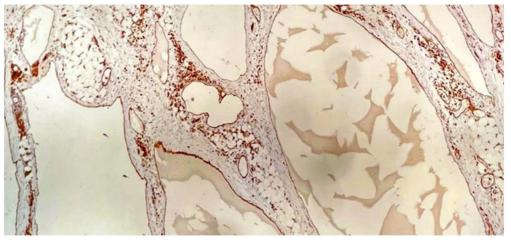

Figure 7: CD31 immunostaining of the lymphatic malformation staining all vascular channels

#### 4. Disscusion

Lymphangiomas are benign tumors of lymphatic origin first described in 1828 by Radenbacker [2]. Incidence of these tumors is 1:20,000 to 1:250,000 with mean age of presentation being 2 years and a male predominance [2, 3]. Although the exact etiology is still unknown according to Godart's theory these tumors arise due to anomalous sequestration of lymphoid tissues that fail to communicate with the flow channels or due to obstruction in the passage of flow of lymphatic resulting in blind ended cystic spaces containing lymphoid secretions [2, 3,5]. Secondary causes include inflammatory process, infections, lymphatic obstruction, abdominal trauma, surgery and radiation therapy may be associated with the development of such tumors [1, 4].

Clinical features of these tumors are non-specific and often misleading however the various symptoms that patients may present with include nausea, vomiting, weight loss, pain and other symptoms of bowel obstruction [1-7]. Our patient also presented with complaints of abdominal pain and distension. On examination in approximately 58% of these patients mostly have a painless mass that is soft and mobile 3, as seen in our case. Imaging plays an important role in the evaluation and diagnosis of these patients with ultrasonography being the primary investigation, often sufficient to delineate the basic features of the palpable masses their location, size, content and relation to adjacent viscera's. However, a contrast enhanced CT scan is the imaging modality of choice. These appear as homogenous cystic masses with wall enhancement, CT scan can more clearly demonstrate the location, extension and degree of vascular involvement [1-7]. In our case there was a large non enhancing multi-loculated cystic masses extending from the epigastric region up to the pelvis, bulk of the mass was seen within the pelvis and in mid abdomen. There was no evidence of calcification, fat, or solid component. The mass was abutting and displacing the adjacent small and large bowel loops without evidence of intra-luminal extension. There was no evidence of bowel obstruction or dilation.

The ultimate diagnosis is dependent on the histopathology. Surgical resection of the mesenteric lymphangiomas is the ultimate treatment in order to avoid the complications that may occur due to the tumor [1-7].

#### 5. Conclusion

Mesenteric lymphangiomas are a rare presentation, but may result in serious complications including torsion, infection, bleeding and rupture of cystic masses. It is therefore important for the clinicians, radiologists and the histo-pathologist to be aware of this rarely occurring tumor and its basic features.

#### 6. Ethical Review

This case report was written and images of patient's CT scan, Ultrasonography, and Histopathology were added after taking consent from patient's parents and patient's identity is not shown here and will be kept confidential.

#### References

- Shayesteh S, Salimian KJ, Fouladi DF, Blanco A, Fishman EK, Kawamoto S. Intra-abdominal lymphangioma: A case report. Radiology Case Reports. 2021; 16(1): 123-7.
- Villalon G, Weissenstein A, Luchter E, Bittmann S. Abdominal Lymphangioma in Children: A Pediatric Retrospective Chart Review of 16 Cases. J Regen Biol Med. 2021; 3(3): 1-5.
- 3. Katı Ö, Güngör Ş, Kandur Y. Mesenteric cystic lymphangioma: Case report. Journal of pediatric surgery case reports. 2018; 35: 26-8.
- Kumar B, Bhatnagar A, Upadhyaya VD, Gangopadhyay AN. Small intestinal lymphangioma presenting as an acute abdomen with relevant review of literature. Journal of clinical and diagnostic research: JCDR. 2017; 11(6): PD01.
- Naganuma H, Ishida H, Komatsuda T, Hakamada M, Sawada T, Satoyoshi R, Enomoto K, Miyauchi T. Sonographic findings in two cases of lymphangioma of the mesocolon in adults. Journal of Clinical Ultrasound. 2018; 46(1): 78-81.
- Pang LC. Acute abdominal conditions in mesenteric lymphangioma. Southern medical journal. 1990; 83(4): 467-70.
- Konen O, Rathaus V, Dlugy E, Freud E, Kessler A, Shapiro M, Horev G. Childhood abdominal cystic lymphangioma. Pediatric radiology. 2002; 32(2): 88-94.