# Annals of Clinical and Medical Case Reports

Case Report

# Intravenous & Endocavitary Contrast Enhanced Ultrasound (CEUS) in Multiseptated Pyogenic Liver Abscess Drainage

Filippou  $P^{1,2,3}$ , Bazinas  $T^2$ , Loxas  $D^2$ , Papadopoulos  $P^{1,2}$  and Doryforou  $O^{1^{\ast}}$ 

<sup>1</sup>Ultrasound Imaging Department, 251 Airforce General & Veterans Hospital, Athens, Greece

<sup>2</sup>Interventional Radiology Laboratory, 251 Airforce General & Veterans Hospital, Athens, Greece

<sup>3</sup>2<sup>nd</sup> Department of Radiology, National and Kapodistrian University of Athens, Athens, Greece

Volume 3 Issue 4 2020

Received Date: 15 Mar 2020

Accepted Date: 16 Mar 2020

Published Date: 24 Mar 2020

# 2. Key words

Liver abscess drainage; Contrast-Enhanced Ultrasound; Endocavitary CEUS; Sonovue; Image guided intervention

#### 1. Abstract

Pyogenic liver abscess is a potentially life-threatening pathology, while image-guided drainage is highly indicative as first-line treatment approach. We report the case of an 84-year-old woman, diagnosed with large multiseptated pyogenic liver abscess, aiming to stress out the immense contribution of both intravenous and endocavitary administration of Sonovue<sup>®</sup> (Bracco-Milan) in US-guided percutaneous interventional procedures.

**3. Abbreviations:** CEUS: Contrast-Enhanced Ultrasound; US: Ultrasound; CT: Computerized Tomography; MRI: Magnetic Resonance Imaging; MI: Mechanical Index; IV: Intravenous; PLA: Pyogenic Liver Abscess

### 4. Introduction

Throughout the last decades, an imaging revolution with the accretive use of Ultrasound Contrast agents (UCAs) and a gradual establishment of Contrast Enhanced Ultrasound (CEUS) as an imaging technique, are being witnessed. Although the value of CEUS in diagnostic practice have been demonstrated by numerous studies, the utilization of UCAs in interventional procedures has been emerging the last few years, either with intravenous or endocavitary administration [1].

On the other hand, pyogenic liver abscess (PLA) is a high mortality associated pathology with a rate ranging from 10-40% [2]. Nowadays, the vast majority of etiologies of PLAs concern pathologic conditions of the biliary tract, when a certain risk factor is present [3]. Combined antibiotic therapy and image-guided percutaneous drainage have become the first-line treatment in most cases, greatly improving patients' prognosis, hence the decrease of the mortality rate to 6.31% [3-5].

In this study, the feasibility of intravenous and intracatheter ad-

\*Corresponding Author (s): Ortansia Doryforou, Head of Imaging Department of Ultrasound, 251 Airforce General & Veterans Hospital, 3, P. Kanellopoulou Av., 11525, Athens, Greece, E-mail: odoryforou@yahoo.gr

ministration of Sonovue<sup>™</sup> as an UCA in management of a complex PLA is demonstrated, aiming to stress out Contrast Enhanced Ultrasound contribution and possibilities in ultrasound guided interventional procedures, as well as the benefits arising from the use of UCAs contrary to B-mode imaging, for daily clinical practice, in complex septic liver fluid collections needing percutaneous intervention.

## 5. Case Report

An 84-year-old female with no prior relevant medical history presented to the emergency department with symptoms of acute cholangitis and sepsis. Initial laboratory results demonstrated increased white blood cell (WBC) count (~14X10³) and deranged values of hepatic enzymes and C-Reactive Protein (CRP). Imaging investigation with unenhanced abdominal US, revealed a large (~15X13 cm) hypoechoic micro cystic lesion in the right liver lobe, dilated common bile duct and choledocholithiasis, indicative of liver abscess due to ascending cholangitis. Abdominal CT and MRI scans demonstrated a large multiloculated, peripherally enhancing lesion, with low density (on CT)/hyperintense (on DWI) numerous central regions, involving multiple liver segments (IV, V, VI), confirming the diagnosis of a large multiseptated liver abscess (Figure 1).

Citation: Filippou P, Bazinas T, Loxas D, Papadopoulos P and Doryforou O. Intravenous & Endocavitary Contrast Enhanced Ultrasound (CEUS) in Multiseptat- ed Pyogenic Liver Abscess Drainage. Annals of Clinical and Medical Case Reports. 2020; 3(4): 1-4.

Volume 3 Issue 4-2020 Case Report

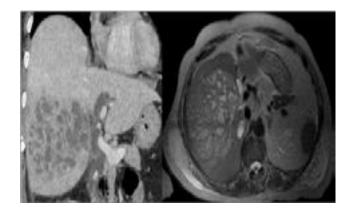

**Figure 1:** Coronal CT reconstruction (portal phase) and axial T2-HASTE MRI sequence. Complex multilocular liver abscess and choledocholithiasis. Note the multiple septa as well as the numerous abscess micro and macro cavities.

Based on literature, image-guided percutaneous drainage was highly recommended, to relieve sepsis before any further surgical treatment [2-4].

The patient was referred to Ultrasound Imaging Department in our hospital for evaluation and percutaneous transhepatic procedure [5]. After obtaining an informed consent by the patient [6], using a Supersonic Imagine Aixplorer Ultimate ultrasound system, a low MI IV CEUS liver scan was performed and under CEUS guidance, an 8 Fr pigtail catheter was placed in liver segment VI using Seldinger technique [7-10]. Due to persisting symptomatology, a diagnostic and interventional follow-up scan in 48 hours was scheduled. Repeat IV CEUS demonstrated a couple of new abscess cavities. The initial drainage catheter was over-the-wire upsized to a 10 Fr counterpart and a couple more of 10 Fr pigtail drainage catheters were placed, using the same technique, into the identified cavities in different liver segments (IV and V respectively). Each percutaneous puncture was followed by endocavitary CEUS, to assess and confirm the accurate site of needle and catheter positioning [11, 12].

Based on EFSUMB guidelines, for IV CEUS, 1 ml Sonovue<sup>™</sup> was administered through a 20 G cannula situated in the left antecubital fossa, followed by a 10 ml flush of normal saline 0,9%, while for endocavitary imaging, a dilution of 0,1 ml Sonovue<sup>™</sup> in 20 ml of saline was injected via needle or through the inserted drainage catheters [13-16].

Successful percutaneous catheter placement and drainage has been beneficial to the patient's condition, followed by an open surgery, treating the underlying cause of the abscess. Intravenous CEUS images were directly comparable to CT and MRI scans, while providing the advantage of real-time three-dimensional planning and tracking of the needle-catheter [16]. Surrounding structures and large vessels were acknowledged and avoided (**Figure 2**).

Endocavitary administration of Sonovue<sup>™</sup> through puncture needle, confirmed communication between abscess cavities predisposing adequate drainage, despite the presence of multiple septae. Intracatheter Sonovue<sup>™</sup> administration confirmed the correct placement of drainage catheters in 3 out of 4 attempts (75%) (**Figure 3**).

With regards the single misplaced catheter attempt, after slight retraction, a complementary Sonovue<sup>®</sup> injection demonstrated the accuracy of the positioning (**Figure 4**). No communication between the abscess and surrounding vessels or bile ducts was detected.

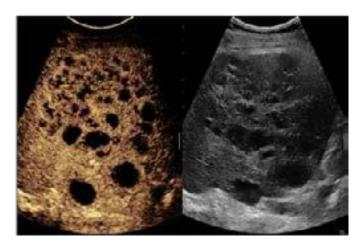

**Figure 2:** Intravenous CEUS in multiseptated liver abscess. CEUS & B-mode side-by-side imaging. IV CEUS is advantageous over B-mode imaging, delineating the cystic parts, as well as the margins of the complex abscess.

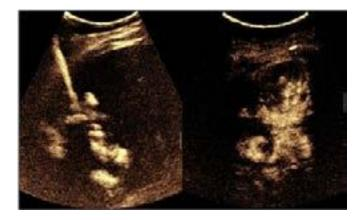

**Figure 3**: Endocavitary CEUS. Intracatheter Sonovue" injection demonstrating proper drainage catheter placement and intracavitary communication between multiple abscess cavities.

#### 6. Results & Discussion

Volume 3 Issue 4-2020 Case Report

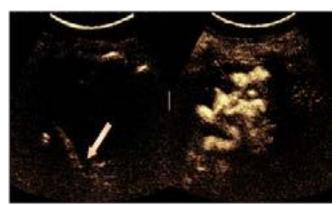

**Figure 4:** Endocavitary CEUS; injection via the misplaced catheter. Note the microbubble jet over the liver capsule to the peritoneal cavity (arrow). Following a slight retraction, intracatheter Sonovue\* injection demonstrates correct catheter sitting.

On the contrary to other contrast-enhanced modalities, CEUS is a cost-effective, radiation-free and real-time examination and may be performed bedside, proving portability as an important characteristic for image-guided interventional procedures. Moreover, modern second generation UCAs (such as Sonovue<sup>®</sup>) have a non nephrotoxic profile and their administration is rarely complicated with allergic or severe adverse reactions [1, 11, 14, 16].

CEUS is a well proven imaging modality that improves the detection and characterization of a liver abscess, with the presence of rim enhancement (in arterial phase), septa enhancement (honeycomb appearance), no enhancement in the cystic areas and venous hypoenhancement being the most common imaging features of this certain pathology [10]. While hepatic abscesses require the careful assessment of several aspects (number of lesions, size, content, extent of the abscess and presence of fistulas) CEUS improves imaging quality, thus being very useful for interventional procedure planning and process [9-11].

#### 7. Conclusion

Pre-interventional intravenous CEUS is a useful tool, providing substantial details in PLA imaging. Abscess cavities, as long as the surrounding structures can be distinctly depicted, in order to plan the ideal track towards the target sites [12, 14, 16, 17].

In concordance with current literature, endocavitary injection of Sonovue<sup>®</sup> in PLA has been an invaluable process in our case, delineating the abscess cavities, confirming inter septal communication and allowing the identification of correct positioning of drainage catheters [15, 16, 18-21].

The utilization of both intravenous and endocavitary CEUS could further assist interventional radiologists in management of complex liver abscesses, increasing the success rate in drainage, whilst lessening the complication rates and the patient-doctor radiation induced.

#### References

- Nolsøe CP, Nolsøe AB, Klubien J, Pommergaard HC, Rosenberg J, Meloni MF, et al. Use of Ultrasound Contrast Agents in Relation to Percutaneous Interventional Procedures: A Systematic Review and Pictorial Essay. J Ultrasound Med. 2018; 37: 1305-24.
- 2. Mavilia MG, Molina M, Wu G. The Evolving Nature of Hepatic Abscess: A Review. J Clin Transl Hepatol. 2016; 4: 158-68.
- Serraino C, Elia C, Bracco C, Rinaldi G, Pomero F, Silvestri A, et al. Characteristics and management of pyogenic liver abscess: A European experience. Medicine (Baltimore). 2018; 97: e0628.
- 4. Lübbert C, Wiegand J, Karlas T. Therapy of liver abscesses. Viszeral-medizin. 2014; 30: 334-41.
- Cai YL, Xiong XZ, Lu J, Cheng Y, Yang C, Lin YX, et al. Percutaneous needle aspiration versus catheter drainage in the management of liver abscess: a systematic review and meta-analysis. HPB (Oxford). 2015; 17: 195-201.
- Lorentzen T, Nolsøe CP, Ewertsen C, Nielsen MB, Leen E, Havre RF, et al. EFSUMB Guidelines on Interventional Ultrasound (INVUS), Part I. General Aspects (long Version). Ultraschall Med. 2015; 36: 1-14.
- Huang DY, Yusuf GT, Daneshi M, Ramnarine R, Deganello A, Deganello A, et al. Contrast-enhanced ultrasound (CEUS) in abdominal intervention. Abdom Radiol (NY). 2018; 43: 960-76.
- Kunze G, Staritz M, Köhler M. Contrast-enhanced ultrasound in different stages of pyogenic liver abscess. Ultrasound Med Biol. 2015; 41: 952-9.
- Kishina M, Koda M, Tokunaga S, Miyoshi K, Fujise Y, Kato J, et al.
   Usefulness of contrast-enhanced ultrasound with Sonazoid for evaluating liver abscess in comparison with conventional B-mode ultrasound. Hepatol Res. 2015; 45:337-42.
- Popescu A, Sporea I, Şirli R, Dănilă M, Mare R, Taşcău OG, et al. Does Contrast Enhanced Ultrasound improve the management of liver abscesses? A single centre experience. Med Ultrason. 2015; 17: 451-5.
- Sparchez Z, Radu P, Sparchez M, Vasile T, Anton O, Tantau M. Intracavitary applications of ultrasound contrast agents in hepatogastroenterology. J Gastrointestin Liver Dis. 2013; 22: 349-53.
- Girlich C, Büttner R, Schacherer D, Klebl F. Contrast-enhanced sonographic drainage control: a feasibility study. Z Gastroenterol. 2011;

Volume 3 Issue 4-2020 Case Report

- 49: 1470-4.
- 13. Dietrich CF, Averkiou M, Nielsen MB, Barr RG, Burns PN, Calliada F, et al. How to perform Contrast-Enhanced Ultrasound (CEUS). Ultrasound Int Open. 2018; 4: 2-15.
- 14. Claudon M, Dietrich CF, Choi BI, Cosgrove DO, Kudo M, Nolsøe CP, et al. Guidelines and good clinical practice recommendations for contrast enhanced ultrasound (CEUS) in the liver--update 2012: a WFUMB-EFSUMB initiative in cooperation with representatives of AFSUMB, AIUM, ASUM, FLAUS and ICUS. Ultraschall Med. 2013; 34: 11-29.
- Dietrich CF, Lorentzen T, Appelbaum L, Buscarini E, Cantisani V, Correas JM, et al. EFSUMB Guidelines on Interventional Ultrasound (INVUS), Part III - Abdominal Treatment Procedures (Long Version). Ultraschall Med. 2016; 37:1-32.
- Sidhu PS, Cantisani V, Dietrich CF, Gilja OH, Saftoiu A, Bartels E, et al. The EFSUMB Guidelines and Recommendations for the Clinical Practice of Contrast-Enhanced Ultrasound (CEUS) in Non-Hepatic Applications: Update 2017 (Long Version). Ultraschall Med. 2018; 39: 2-44.
- Feier D, Socaciu M, Anton O, Al Hajjar N, Badea R. The combined role of intravenous contrast enhanced ultrasound (CEUS) and computed tomography (CT) in liver abscess diagnosis. Chirurgia (Bucur). 2012; 107: 343-51.
- Ignee A, Jenssen C, Cui XW, Schuessler G, Dietrich CF. Intracavitary contrast-enhanced ultrasound in abscess drainage-feasibility and clinical value. Scand J Gastroenterol. 2016; 51: 41-7.
- Heinzmann A, Müller T, Leitlein J, Braun B, Kubicka S, Blank W. Endocavitary contrast enhanced ultrasound (CEUS)--work in progress. Ultraschall Med. 2012; 33:76-84.
- Müller T, Blank W, Leitlein J, Kubicka S, Heinzmann A. Endocavitary contrast-enhanced ultrasound: a technique whose time has come? J Clin Ultrasound. 2015; 43:71-80.
- Moore S, Yusuf GT, Sidhu PS. A novel use of Intracavity and intravenous CEUS: The delineation of hepatic abscess formation and conformation of catheter placement. EFSUMB Case of The Month May 2019. Retrieved from http://www.efsumb.org/blog/archives/8993.