

## Acute Upper Arm Ischemia in a Patient with Human Immunodeficiency Virus Infection: Underwent Successful Surgical Thromboembolectomy

Rehman ZU\*, Begum S, Hashmi FA

Department of Surgery, The Aga Khan University, Pakistan

Volume 1 Issue 2- 2018

Received Date: 19 Aug 2018

Accepted Date: 02 Sep 2018

Published Date: 11 Sep 2018

### 2. Key words

HIV; Primary thrombosis; Thromboembolectomy

### 1. Abstract

Patients with human immunodeficiency virus (HIV) are in hypercoagulable state due to various coagulation abnormalities and at increased risk for thromboembolic events. We report acute upper arm ischemia caused by spontaneous thromboembolism with no identified source in a patient with HIV infection. Patient underwent successful surgical thromboembolectomy and had good postoperative recovery. Physicians should be aware of thromboembolic disease as the possible complication of HIV.

### 3. Introduction

Increased risk of venous thromboembolism is well recognized in patient with human immunodeficiency virus (HIV), and the disease has been suggested to represent a pre-thrombotic state. Even so, little exist in literature concerning arterial thromboembolism causing upper arm ischemia in patients with HIV. We report a case report of acute embolic occlusion of non-diseased brachial and axillary artery in a 42 years old man with HIV infection.

### 4. Case Report

A 42 years man with HIV infection presented to Emergency Department with acute left upper arm pain lasting for 6-7 hours. Pain was acute in onset, severe in intensity, continuous and now was associated with numbness of forearm. He was on Highly Active Antiretroviral Therapy (HAART). There was no history of cardiac disease. At physical examination, normal arterial pulses were present in right (unaffected) arm, but no pulses or doppler signals were found at or below the brachial artery in left upper arm [1,2]. The left upper arm was cyanotic and markedly cooler than the right arm. Capillary refill was markedly delayed and there was evidence of sensory loss in finger tips. Patient was accompanied by dopplerultrasound showing total occlusion of left axillary and brachial artery with acute thrombus and no visible distal flow. After blood samples were drawn for laboratory

studies, intravenous heparin was started. An electrocardiogram showed normal sinus rhythm. Hemoglobin was 13.1 g/dl, WBC  $10 \times 10^9/l$ , Platelets count were  $288 \times 10^9/l$ . International normalized ratio (INR) and partial thromboplastin time (PTT) were within normal laboratory limits. The patient underwent thromboembolectomy through lazy 'S' incision in left elbow fossa under general anesthesia (Figure. 1). Longitudinal arteriotomy was made just above the bifurcation of brachial artery and thrombus was removed both proximally and distally with the help of Fogarty balloon catheter. After clearing the arterial tree, longitudinal arteriotomy closed with vein patch. Grossly the arterial wall was normal [2,3]. Postoperatively patient has palpable pulses and hand became warmer and pink. He received postoperatively continuous intravenous heparin infusion which was overlapped with oral anticoagulants. Patient was discharged on oral warfarin and advised to maintain INR in therapeutic range. On follow up at 2 months, he had no recurrence of symptoms and having viable, functional limb.

Echocardiogram showed no abnormality. Levels of Protein C, Protein S, Antithrombin III, and Factor V Leiden were within normal laboratory limits.

\*Corresponding Author (s): Zia-Ur- Rehman, Department of Surgery, The Aga Khan University, Pakistan, E-mail: ziaur.rehman@aku.edu



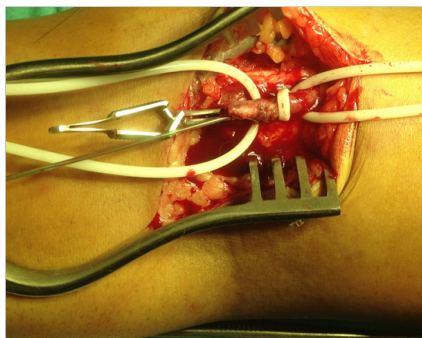

**Figure 1:** Thrombus extracted from the brachial artery with the help of Fogarty Catheter.

## 5. Discussion

Patients with human immunodeficiency virus (HIV) have various coagulation abnormalities as well as increased risk for development of clinical thrombosis and subsequent embolic events. Abnormalities predisposing to a hypercoagulable state that have been detected in HIV patients include antiphospholipid antibodies, lupus anticoagulants, increased von Willebrand factor, deficiency in Protein C and S, antithrombin and heparin cofactor. Factors such as opportunistic infections and neoplasm may also contribute to the hypercoagulable state and hence to thrombotic events.

HIV/AIDS associated vasculopathy was first recognized as an entity in 1987. Since then there has been several reports on large vessel vasculopathy associated with HIV/AIDS and few of these have dealt with peripheral arterial thrombosis and its management. Pathogenesis of HIV/AIDS associated vasculopathy is multifactorial. HIV may produce protein-wasting nephropathy or endothelial cell injury, both of which may possibly contribute to alterations in circulating levels of anticoagulant proteins. Furthermore, reduction in CD4+ cell count to less than 200 cells/mm<sup>3</sup> has been observed in patients with thromboembolic complication. Nair et al. [4] first described the pathology in detail, which was regarded as unique to HIV/AIDS vasculopathy. They noted that inflammation was centered on the vasa vasorum in the adventitia and was characterized by a vasculitis in which the vessels were surrounded by a cuff of neutrophils, monocytes and plasma cells, which ultimately lead to occlusion of vasa vasorum with resultant transmural fibrosis and necrosis. This either leads to HIV associated aneurysm formation or localized thrombosis. HIV-related thrombosis, which is segmental, shows a histological picture with inflammatory changes confined to the vasa vasorum with bland organizing luminal thrombus. The striking feature of this disease is the normality of the arterial tree proximal to

the thrombosed arteries by duplex ultrasonography, angiography and macroscopic appearance. The other remarkable feature is the thrombosis of all distal vessels with no demonstrable runoff. Duplex ultrasound also showed hypoechoic 'spotting' in the arterial wall, the 'string of pearls sign', which also has been observed in patients with HIV associated arterial aneurysm [5,6].

Surgical thromboembolectomy is effective in restoring the circulation as was this case. Percutaneous mechanical thrombectomy and thrombolysis has been also found effective in various case reports.

The duration of necessary anticoagulation is unknown, but generally these are candidates for prolonged anticoagulation due to coagulation abnormalities present in a patient of HIV/AIDS.

## 6. Conclusion

This case highlights arterial ischemia caused by spontaneous thrombosis in a patient with HIV. The clinical diagnosis of limb threatening ischemia was prompt, as was intervention. Surgical embolectomy restored upper extremity circulation. Physicians should be aware of thromboembolic disease as the possible complication of HIV.

## References

1. Saber A, Aboolian A, Laraja R, Baron H, Hanna K. HIV/AIDS and the risk of deep venous thrombosis: a study of 45 patients with lower extremity involvement. *Am Surg*. 2001; 67: 645-7.
2. Joshi VV, Pawel B, Connor E. Arteriopathy in children with acquired immunodeficiency syndrome. *Pediatr Pathol*. 1987; 7: 261-275.
3. Copur A, Smith P, Gomez V, Bergman M, Homel P. HIV infection is a risk factor for venous thromboembolism. *AIDS Patient Care STDs*. 2002; 16: 205-9.
4. Nair R, Abdool Carrim ATO, Chetty R, Robbs JV. Arterial aneurysms in patients infected with human immunodeficiency virus: a distinct clinicopathological entity? *J Vasc Surg*. 1999; 29: 600-7.
5. Woolgan JD, Ray R, Maraj K, Robbs JV. Colour Doppler and grey scale ultrasound features of HIV-related vascular aneurysms. *Br J Radiol* 2002; 75:884-888.
6. Bush RL, Bianco CC, Bixler TJ, Lin PH, Lumsden AB. Spontaneous arterial thrombosis in a patient with human immunodeficiency virus infection: Successful treatment with pharmacomechanical thrombectomy. *J Vasc Surg*. 2003; 38: 392-5.